

ORTHODONTIC TREATMENT WITH GNI ORTHO SMART ANCHOR IZ-SCREW

© Dr. Aleksandr Matusevich

- *Graduated from Dental faculty of Belarussian State Medical University at Minsk*
- *Work at Department of orthodontics of Belarussian State Medical University*



Dr. Aleksandr Matusevich presents the clinical case of IZ-screws application in orthodontic treatment as follows:

1. Patient information

Female, 23 years old

2. Status at the time of consultation

Dental crowding, malocclusion, gummy smile, distal displacement of the lower jaw

3. Patient requirements

Cosmetic and chewing function improvement

4. Methods of diagnosis

Clinical diagnosis, CBCT, lateral cephalometry

5. Results of diagnosis

Distal bite, deep bite

6. Treatment plan

1. Distal displacement of the lateral group of teeth in the upper jaw.

2. Normalization of the position of the lower jaw, incisor overlap, occlusal contacts.

Stainless steel IZ-screws 14 mm long and 2 mm in diameter to be installed into the subzygomatic ridge of the upper jaw on both sides. Model number SA-2014I by GNI ORTHO to be used.

7. Treatment period

1. 14 month

2. IZ-screw SA2014I from 4th month. Duration: 11 month

8. Conclusions about the product

1. For the patient the entire period of using the IZ-screw was comfortable and without complaints.

2. I, as a doctor, noticed a good design, integration and stability of the screw under load, resistance to deformation. It proved to be of excellent quality throughout the treatment.

Image 1. Before the treatment



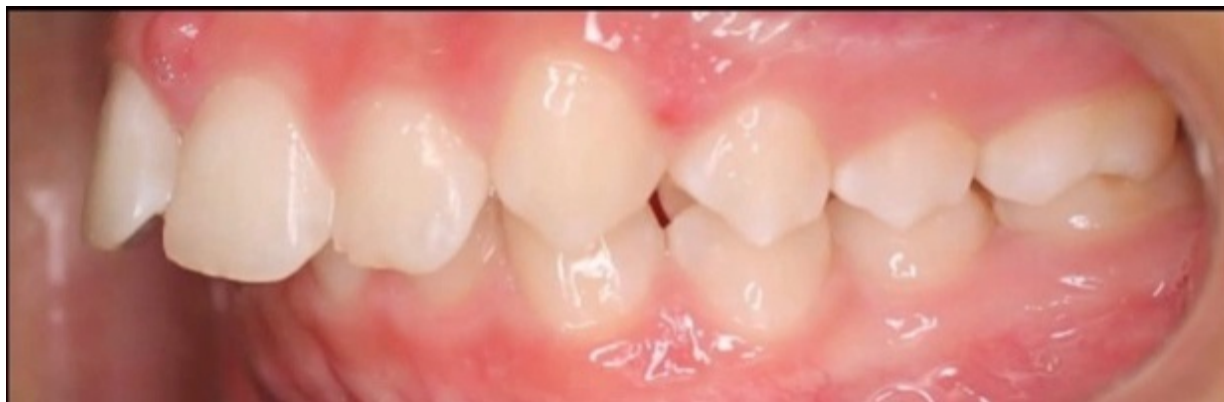

Image 2. 11th month of the treatment



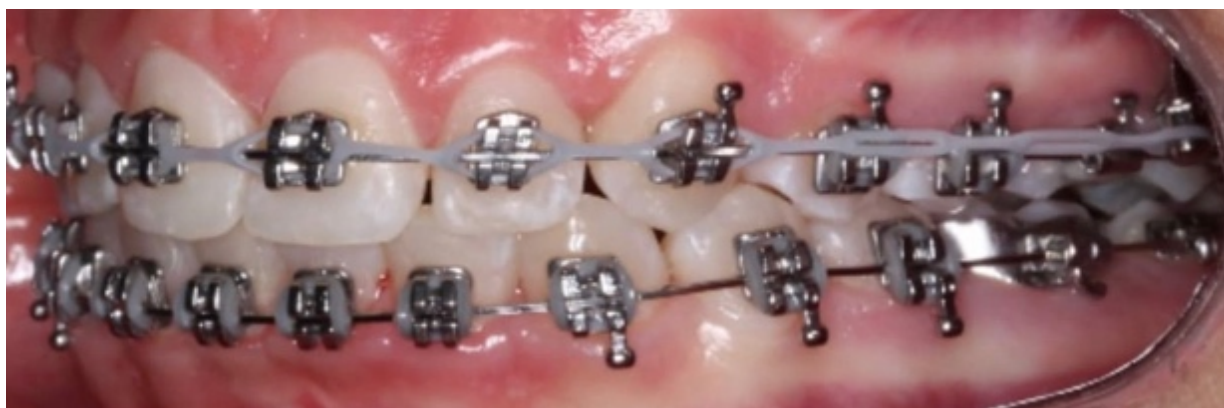

Image 3. After the treatment

